

Ultrasound Examination Report

Patient :
Modality :
Body Part :
Purpose of study :

? ?? (182498)
US
breast US ?? ???
Screening

Report Date :
Study Date :
Physician :

2024-01-26 15:50
2024-12-09
KO SEUNG SANG



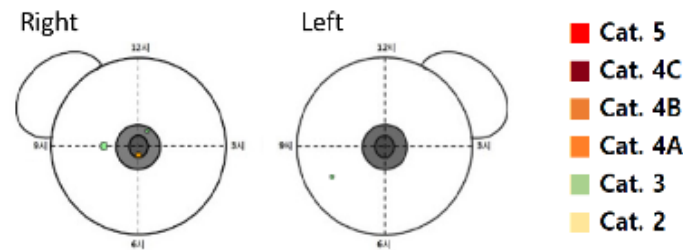

Finding

Breast Composition : Heterogeneous
Duct Dilatration : None

Right breast

- 1. 0.32x0.28 cm, hypoechoic, oval, parallel, circumscribed mass at the 1 o'clock, 2cm from nipple, category 3.
- 2. 0.45x0.50 cm, complex, irregular, not parallel, indistinct mass at the 6 o'clock, 1cm from nipple, category 4a.
- 3. 0.67x0.83 cm, hypoechoic, oval, parallel, indistinct mass at the 9 o'clock, 4cm from nipple, category 3.

Right axilla

No mass or enlarged lymph node.

Left breast

- 4. 0.26x0.32 cm, hypoechoic, oval, parallel, circumscribed mass at the 8 o'clock, 7cm from nipple, category 3.

Left axilla

No mass or enlarged lymph node.

----- Examined and Reported by SeungSang KO M.D., Ph.D.